# Upper extremity disorders in Keyboard players



### The ICSOM Study 1988

- 47/48 ICSOM orchestras reported 82% of musicians reported a "medical problem"
- 72% indicated that the problem affected their performance
- Peak age: 35-45

# Hochberg 1983

"Keyboard and string musicians present with the greatest number of hand and arm problems"

- Right arms are affected twice as often as left arms
- The ring and small fingers are most commonly affected
- Female musicians are far more likely to be affected than men (Smaller hand size, small joint laxity) in overuse pain but less likely in movement disorders

### Factors that impact

- Poor physical conditioning
- Long uninterrupted playing with multiple repetitions
- Poor posture, technique, practice routinue
- High stress: internal and external (deadlines)
- Peer and family pressure to "succeed"
- Depression

### Extrinsic factors

- Sports participation 35%
- Household accidents 24%
  - Lacerations, crush injuries
- Motor vehicle accidents 11%
- Falls
  23%

# Sports Injuries

Highest in school and recreational amateur musicians

### Presentation of Disease

Musicians are affected in two ways:

1. conditions caused by playing

 outside activities that cause disease or injury that have special impact on musicians

### Predominant complaints

- Pain
- Weakness
- Tightness
- Numbness
- Loss of muscle control

### Playing can cause:

- Chronic neck strain; cervical disc disease cervical joint degeneration
- Rotator cuff tendinitis
- Thoracic outlet syndrome
- Low back strain
- Peripheral tendinitis
- Compressive neuropathy

### Treatment modalities

- Physical (exercise) therapy
- Medications oral and injected
- Technique change
- Instrument modification
- Practice regimen change
- Acupuncture
- Surgery

### Low Back and Neck problems

- Dynamic movement of muscles and joints can be maintained over long periods as it allows continuous blood flow to the area.
- Static postures limit blood flow causing muscle fatigue and constriction and unrelenting pressures on low back discs and facet joints.

## The low back anatomy



Vertebra

Disk

The facet is a joint between vertebrae.

The foramen is an opening between vertebrae.

Nerves exit through foramina and branch out to your body.

#### The Lumbar Curve

The lumbar curve is the hardest-working part of the spine. It carries more weight and moves the most. Aligning this curve helps prevent damage to vertebrae, disks, and other parts of the spine

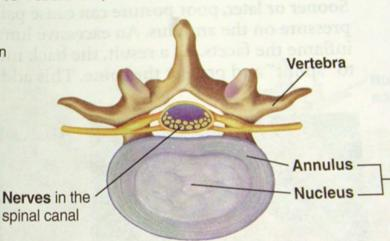

**TOP VIEW** 

#### **Cushioning Disks**

Disks are the soft pads of tissue between the vertebrae. The disks absorb shock caused by movement. Each disk has a spongy center (nucleus) and a tougher outer ring (annulus). Movement within the nucleus allows the vertebrae to rock back and forth on the disks.

### Poor postures

- Prolonged forward bending will strain the back and neck.
- Neck strain will radiate down the shoulders and arms and back pain will radiate down the legs
- Forward torso flexion with arms out stretched exacerbates the problem
- Numbness in the fingers and toes follow as nerves are compressed in the arms and legs

## What can go wrong

to spinit and protect the of

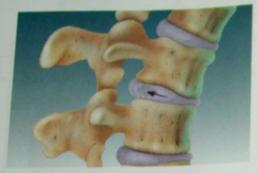

Slouching (flexion) puts pressure on the annulus.

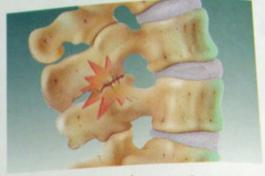

An excessive lumbar curve (extension) harms the facets.

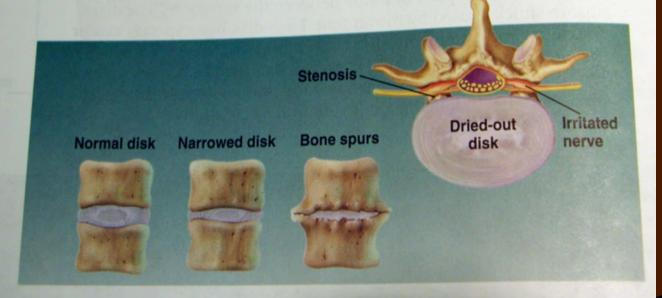

**How Disks Wear Out** 

### Disc Problems

- Prolonged forward flexion of the back and neck will compress the discs between the spinal vertebrae
- The spinal discs have a tough rubbery outside and a gelatinous center
- Leaning forward will force the "jelly" to the back of the disc adjacent the nerve roots. If there is any preexisting injury causing a weakness or crack in the back of the disc, a bulge or herniation can result

# The Cervical Spine

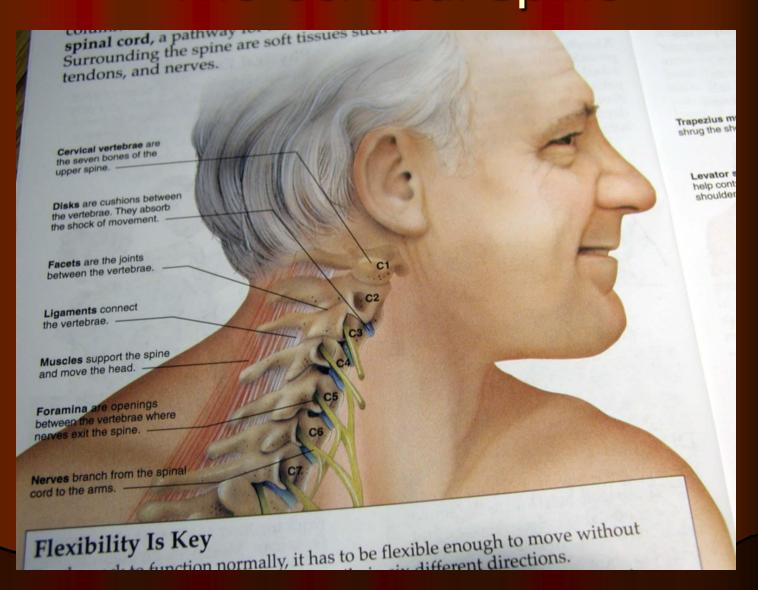

You have a neck problem, you may have a variety of the common symptoms range from muscle tension and pain to number weakness in your shoulders or arms.

Muscle Tension and Spasm You may not be able to move your neck, ams, or shoulders comfortably if you have muscle tension or stiffness in your nck. If your symptoms aren't relieved, pou may experience muscle spasms, or nots of contracted tissue (trigger points) in areas of your neck and shoulders.

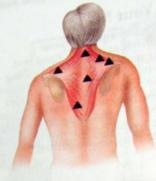

#### Aches and Pains

Dull aches in your head or neck, sharp pains, and swelling of the soft tissue of the neck and shoulders are common symptoms. If there is pressure on the nerves in your neck, your arms or hands may be painful (referred pain).

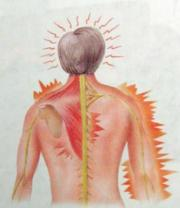

#### Numbness or Weakness

If the nerves in your neck are injured, you may experience numbness, tingling, or weakness in your shoulders, arms, or hands. These symptoms arise when disks or bone spurs press on the nerves in the contract of the in your neck.

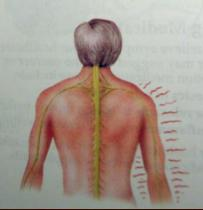

### Back and neck

- Twisting movements cause shearing of the disc tissue hastening degeneration.
- Disc bulges or herniation will cause pressure on spinal nerve roots causing local or radiating pain down the arms (neck) or legs (back)

### Risky Postures

- Standing or sitting for prolonged periods
- Neck: tilting, rotating, head cock in flexion or extension
- Torso: bending, twisting, leaning forward or backward
- Shoulders: lifting, twisting, rolling forward

## "Problem keyboard techniques"

- Octaves
- Chords
- Fortissimo
- Arpeggio
- Presto
- Staccato



Wide extended passages- crossovers

### Management

- Initial management includes postural adjustment, NSAIDS, muscle relaxants, oral steroids, firm supportive mattress, cervical pillow and physical therapy
- If there is unremitting pain or + neuro or systemic findings then imaging is needed
- X-ray, CT scan, MRI +/- contrast
- Surgery for specific lesions only

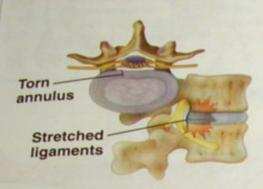

Torn annulus. A sudden movement may cause a tiny tear in an annulus. Nearby ligaments may stretch.

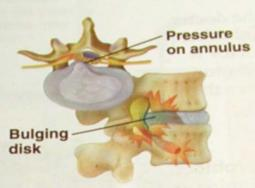

**Bulging disk.** As a disk wears out, the nucleus begins to bulge into the annulus.

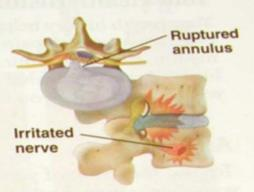

Ruptured disk. As a disk ruptures, its nucleus can squeeze out and irritate a nerve.

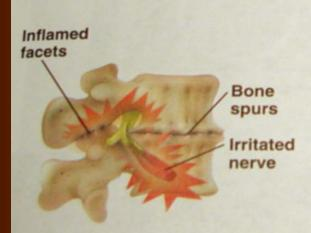

Arthritis. As disks wear out over time, bone spurs form. These growths can irritate nerves and inflame facets.

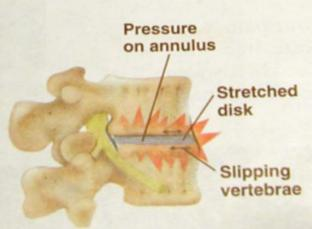

Instability. As a disk stretches, the vertebrae slip back and forth. This can put pressure on the annulus.

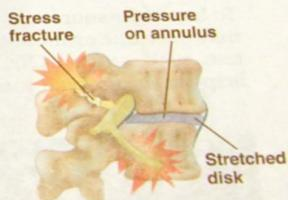

Spondylolisthesis. A crack (stress fracture) can develop in a vertebra. This may put pressure on the annulus, stretch the disk, and irritate nerves.

### Conservative treatment

- Conservative treatment is not synonymous with non- operative treatment
- Conservative treatment is usually the most simple straightforward approach to achieve the optimal result
- This can be non operative or operative depending on the circumstance

### Home stretches



### Non operative treatment

- Is not open ended
- At 6-12 weeks tissue atrophy and weakness set in if the primary problem is not addressed
- The best outcomes occur when the treatment allows the earliest return of movement and strengthening

Surgery can be extremely beneficial to musicians if the indications are strict and a well planned rehabilitation and return- to -play program are executed

## Rotator Cuff Anatomy

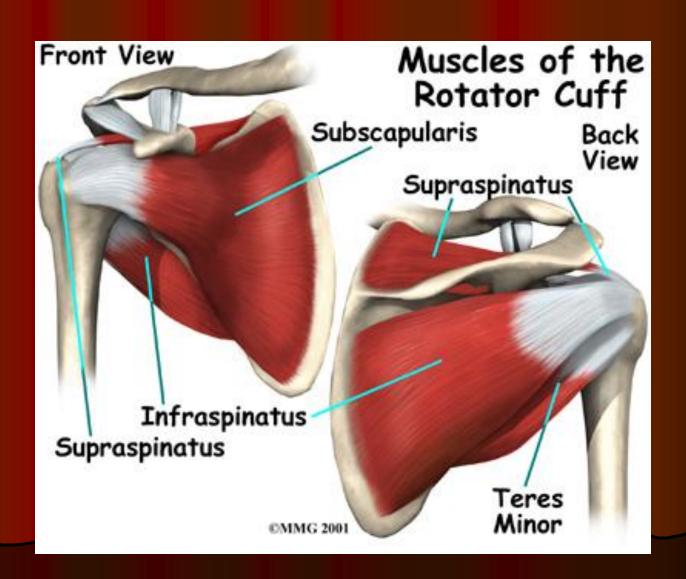

## Shoulder Bursae

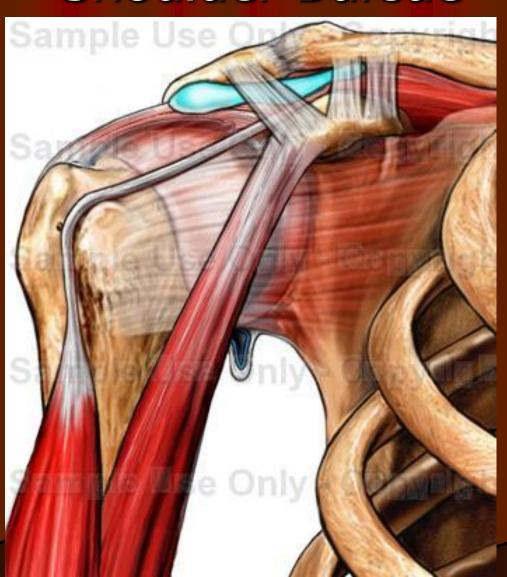

# Trapezius muscle shoulder shrug, moves scapula, arm raise

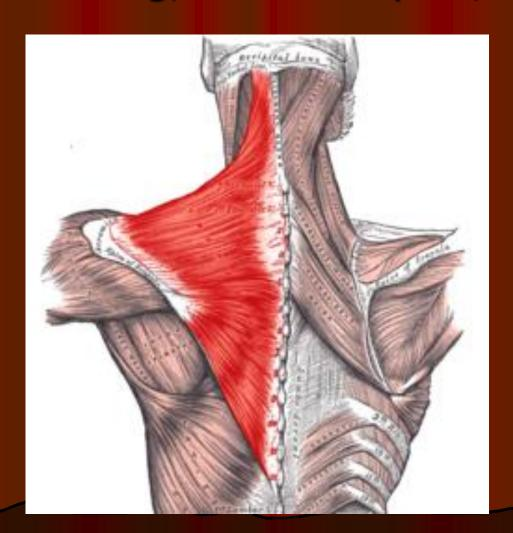

### Rotator Cuff Tendinitis/Bursitis

- Pain, worse at night that can radiate up the side of the neck or down the lateral arm (about 1/3)
- Weakness with painful inability to raise the arm at the side or around the back
- Over time joint stiffness develops (frozen shoulder)

### Mechanism

- Degeneration in Supraspinatus muscle from chronic overuse with loss of blood supply to its tendinous insertion on the humerus causes a superior migration of the humerus under the acromion.
- Impingement and bursal inflammation follows.
- Left alone a degenerative rotator cuff tear will follow

# FULL THICKNESS ROTATOR CUFF TEAR WITH SUBSEQUENT SURGICAL REPAIR

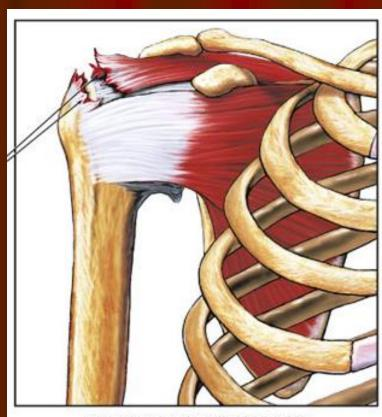

ANTERIOR VIEW OF RIGHT SHOULDER

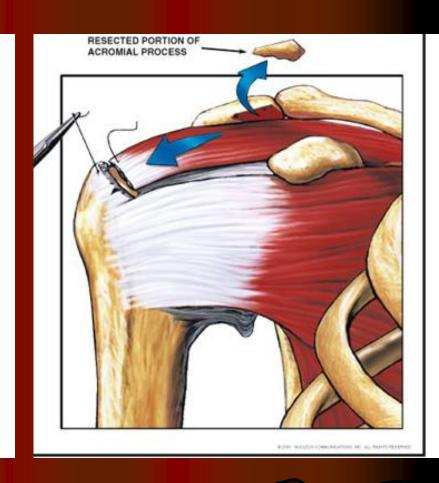

### Management

- For the keyboard: avoid forward droopy shoulders, leaning backward or overarching the upper back
- Check for shoulder weakness apart from the pain. Careful physical exam check for instability, initial x-ray ...calcifications, OA
- One cortisone injection in the subacromial space and /or the AC joint
- NSAID'S, rest, ice, physical therapy

### Management

- Over 75% resolve with above measures
- With persistent pain, further imaging needed...MRI to check for rotator cuff inflammation/tear
- Rule out gall bladder, cardiac, lung, neck problems
- Arthoscopic or open rotator cuff decompression or repair
- Post op rehabilitation

# Lateral Epicondylitis (tennis elbow)

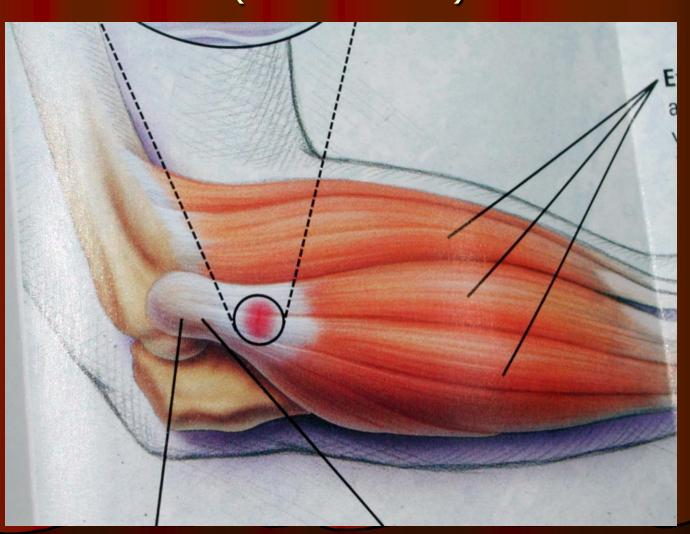

#### Presentation

- Pain at the lateral border or the elbow
- Can last for years, cyclic
- Worse with overhand lifting
- Progressive arm weakness

#### Management

- Rest, ice and splinting
- Counterforce band
- Avoidance of over-handed lifting
- Rehabilitation exercise
- Steroid injection
- PRP injection
- Coblation
- Open surgery

#### EXERCISE TREATMENT FOR TENNIS ELBOWS

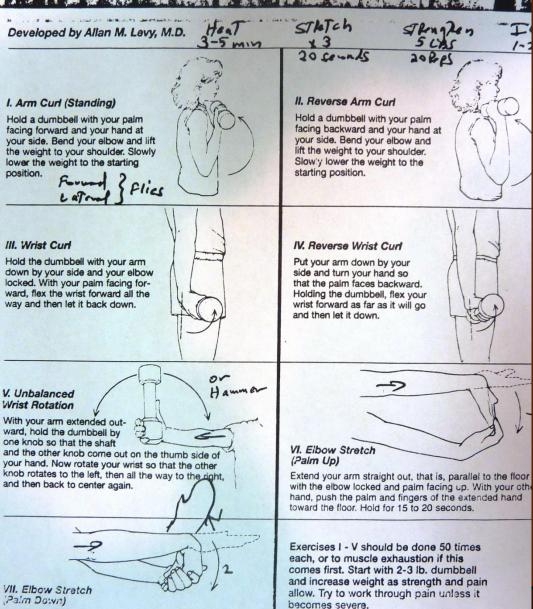

Extend your arm straight out, that is, parallel to the floor with

the eibow locked and palm facing down. Push the top of

your hand and fingers of the extended hand down toward the floor with your other hand. Hold for 15 to 20

Exercises VI & VII - 3-4 repetitions 6-8 times/day for each. Be sure elbow is completely straight to make stretch effective.

## Tennis Elbow Surgery

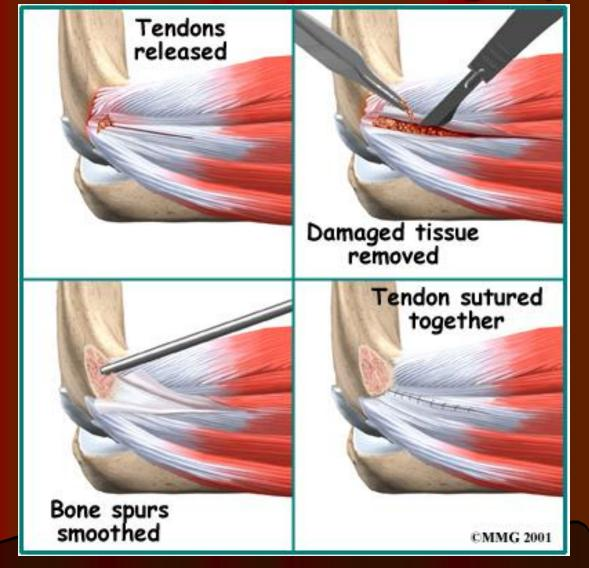

- Peripheral compressive neuropathies
- 1. Carpal tunnel syndrome
- 2. Cubital tunnel syndrome
- 3. Radial tunnel syndrome

Myo-fascial pain syndrome

# Carpal Tunnel Syndrome

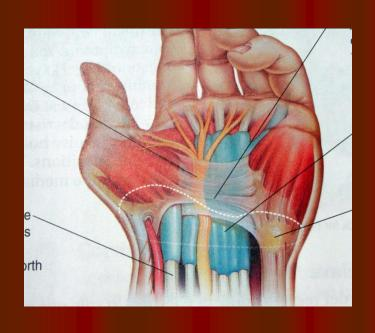

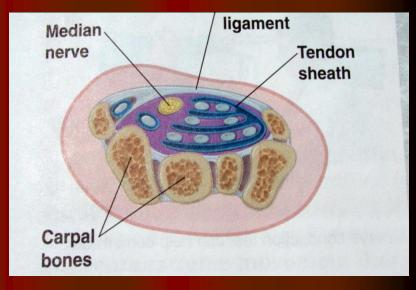

#### Carpal tunnel anatomy

- 9 tendons and the median nerve enter the hand between the thenar and hypothenar muscles
- Tenosynovial thickening crowds out the nerve increasing pressure in the canal
- Pressure on the nerve cause the classic symptoms
- Poor posture while using the keyboard will increase pressure and symptoms

#### Risky postures

- Sustained wrist flexion extension, pinching
- Repeated micro-trauma by repetitive motion i.e. intense repeated up and down motion of the wrist causes swelling of the teno-synovium
- Holding the phone, driving, vibration

#### **Symptoms**

- Radiating night pain into the fingers and up the forearm, constant waking at night
- Numbness into thumb index middle fingers (can involve the whole hand)
- Severe clumsiness, loss of control, weakening grip,
- Progressive difficulty with activities of daily living.

#### Management

- Technical, activity modifications
- Avoid extremes of flexion/extension and ulnar deviation (especially in forte playing)
- Keep wrist in neutral and avoid "roman arch technique" or "wrist cycling"
- Use whole forearm to raise and lower the hand
- While practicing take frequent rest breaks

#### Management

- Beware of non musical activities that can stress the wrist
- Computer use, knitting, bicycle riding, scissors,
- Wrist braces for night use to maintain neutral position while sleeping
- Nerve and tendon gliding exercise
- Contrast baths
- Electro-diagnostic studies
- Surgical intervention open or endoscopic
- "Return to play" rehab program

#### Nerve and Tendon Gliding Exercise

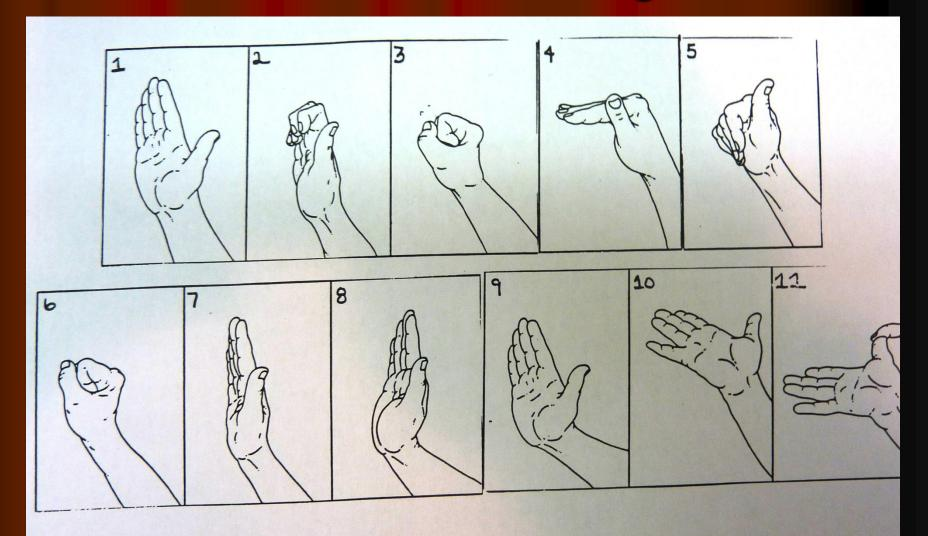

- 1. Hold each position for 7 seconds.
- 2. Perform each series of positions 5 times per day.

# Electrodiagnostic Studies

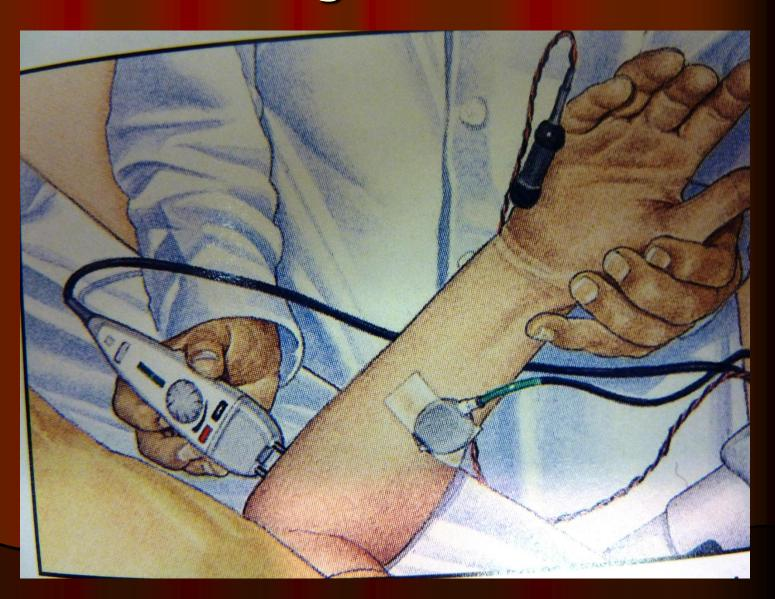

## Cubital tunnel anatomy

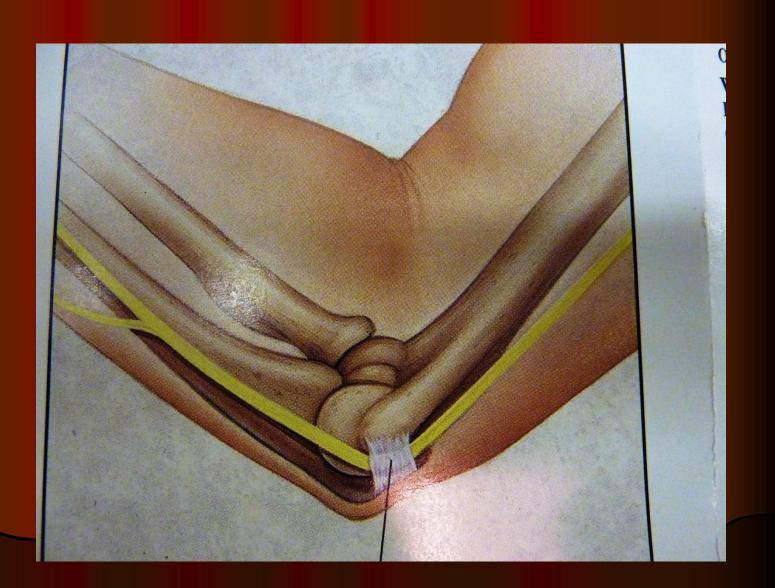

#### Cubital tunnel syndrome

- Entrapment of the ulnar nerve at the elbow
- Prolonged elbow flexion
- Numbness in the 4<sup>th</sup> and 5<sup>th</sup> fingers
- Weakness in the intrinsic muscles of the hand
- Shooting pain into the hand from the elbow
- Muscle atrophy in the hand--posturing

#### Management

- Night bracing in a long arm brace in 30° flexion
- Nerve gliding exercise
- Avoid prolonged elbow flexion postures
- Avoid repetitive elbow flexion/extension
- Avoid putting direct pressure on the elbow
- Surgery- ulnar nerve release/ transposition
- 75% can be treated non- operatively

## Thoracic Outlet Syndrome

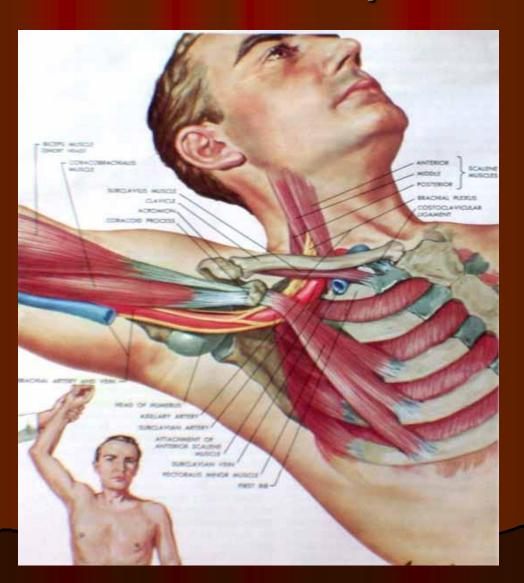

#### Thoracic outlet syndrome

- Compression of the nerves and arteries exiting from the chest and neck by the muscles at the side of te neck, collarbone ant the first rib
- More common in women with long necks and sagging shoulders, tight pectoral shoulders, tight neck muscles, collapsed chest posture.
- Double crush syndrome

#### Thoracic Outlet Syndrome

- Common in people who have prolonged arm lifting postures
- Superficial breathing causing the scalene muscles to elevate the rib cage decreasing the space for the arteries and nerves
- Symptoms include whole arm pain, numbness and weakness in the hand skin color and temperature changes
- PT effective in > 90% the rest need resection of the first rib

#### Arm nerve glides-1

#### BRACHIAL PLEXUS NERVE GLIDING

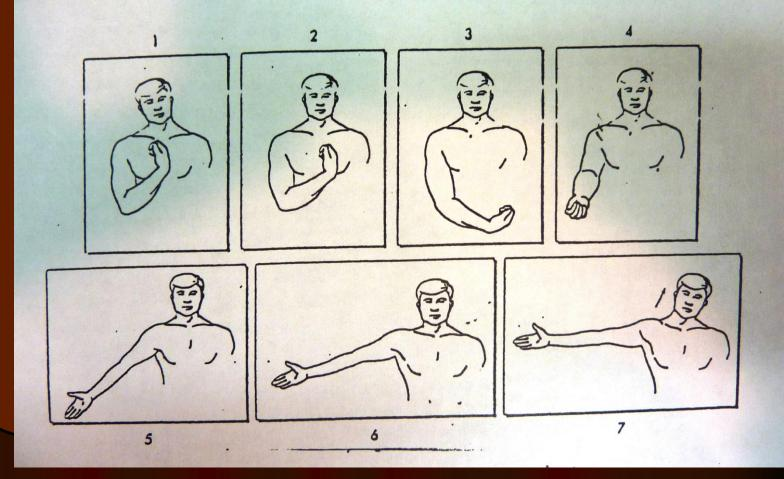

# Arm nerve glides-2

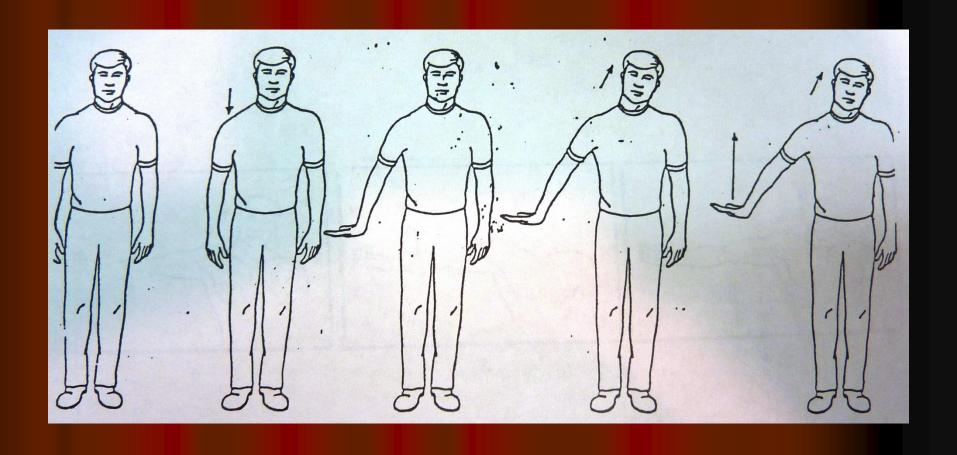

# Arm nerve glides-3

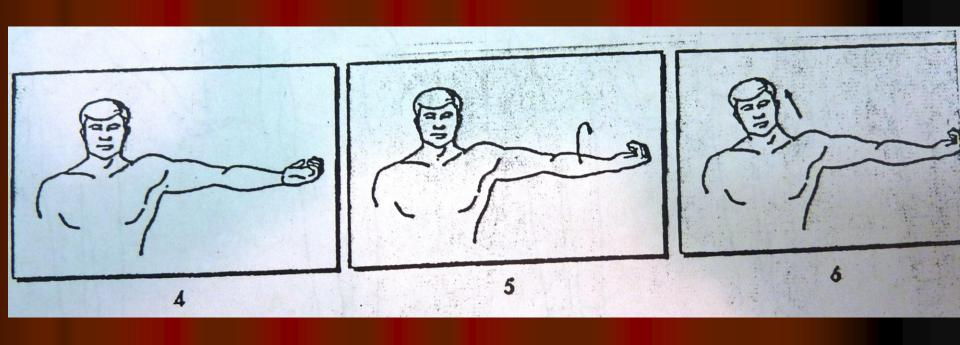

#### Fibromyalgia

- "fibrosititis". myofascial pain syndrome.
- Extremely common female > male x 10
- Trigger points involving muscles tendons ligaments up to 18
- Aching, stiffness, fatigue especially in am.
- Sleep disturbance
- Improper body mechanics
- Intramuscular "knotting" scarring with reduced blood flow

#### Fibromyalgia-2

- Chronic pain worse with repetition, poor posture, stress, cold
- Not progressive, will not become arthritis
- Physical exam, labs are normal
- ?psychosomatic illness?

#### Fibromylagia management

- Lifestyle modification
- Aerobic exercise, yoga, massage (deep tissue...massage balls)
- Relaxation techniques—biofeedback
- Sympathetic therapy- E-stim
- Neurontin, Lyrica

#### Thumb basal joint arthritis

- Osteoarthritis
- Presents in late 40's early 50's
- Pain, deformity, loss of strength, motion, dexterity
- "grinding" at the thumb base
- Progressive
- Loss of cartilage in the trapezium and ligament support at the metacarpal base

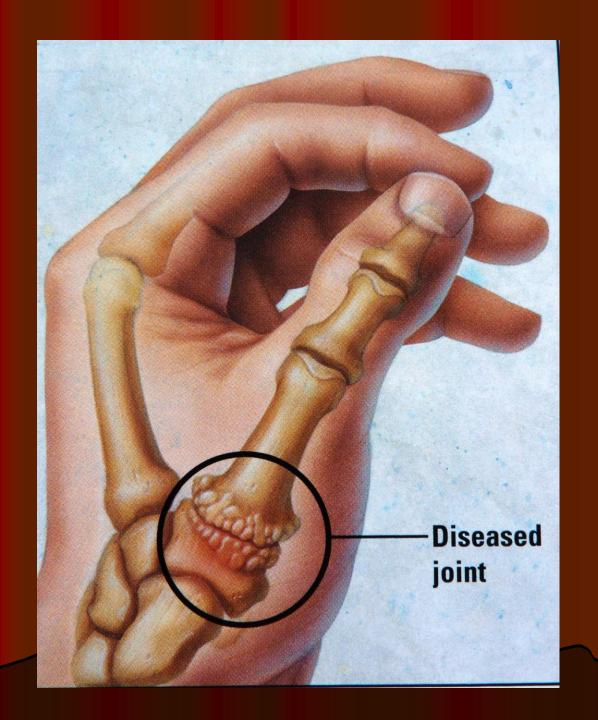

### Basal Joint OA Management

- Early- NSAIDS, joint protection splinting, activity modification, contrast baths with ROM
- Steroid injection
- Surgery: Trapezectomy, interposition arthroplasty w/wo tendon transfer "Artelon" implants
- Early disease- Arthroscopy

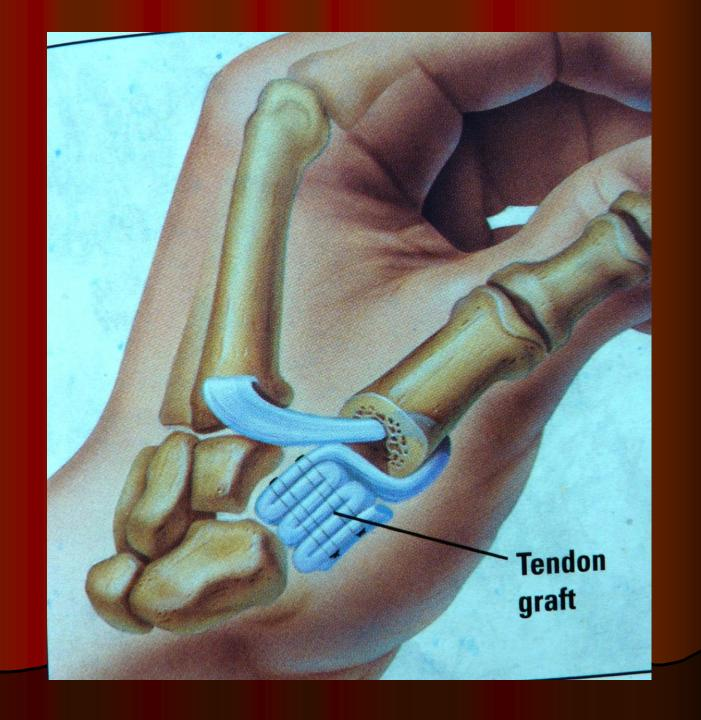

Artelon implant

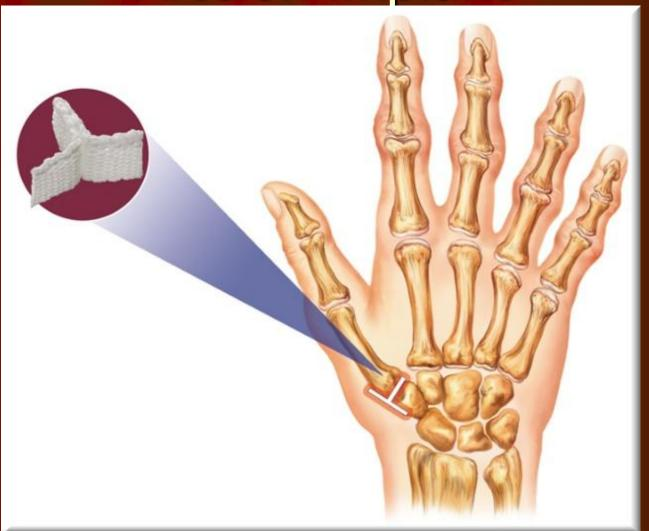

### X-ray appearance

Before surgery



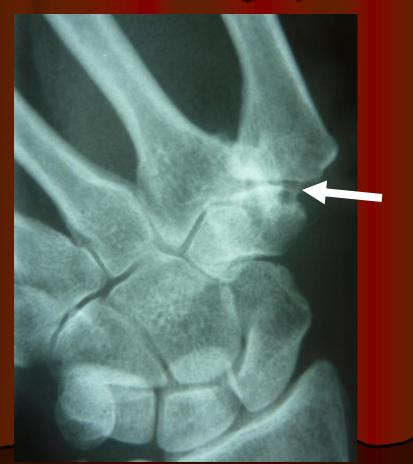

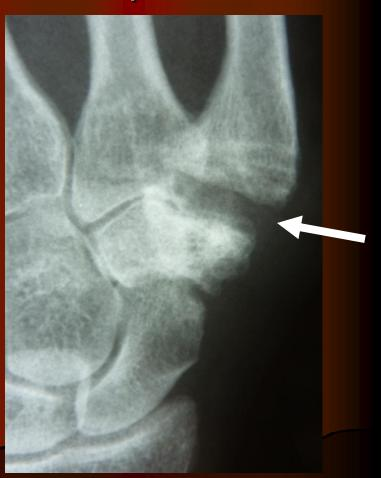

#### Dequervains Tenosynovitis

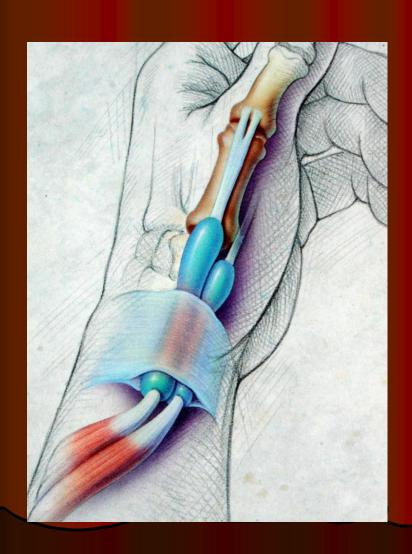

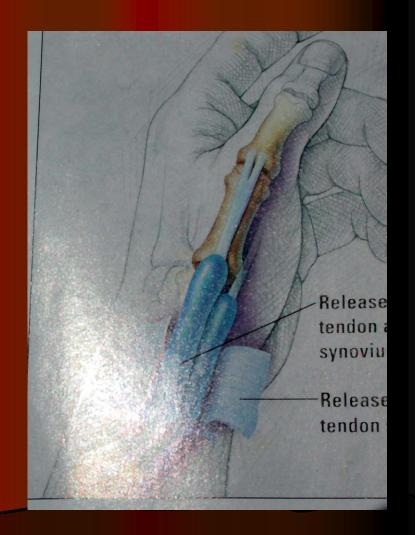

#### DeQuervain's tenosynovitis

- Progressive thumb sided wrist pain made worse with forceful thumb flexion
- Made worse by playing in ulnar deviation of the wrist (wide reaches)
- Steroid injection, braces, surgical release
- While playing the keyboard, minimize thumb angle under the hand when playing arpeggios if possible

# Trigger digits

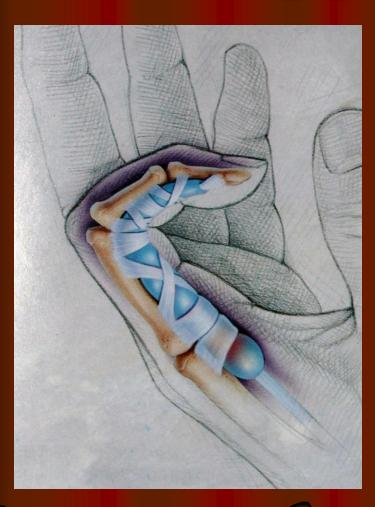

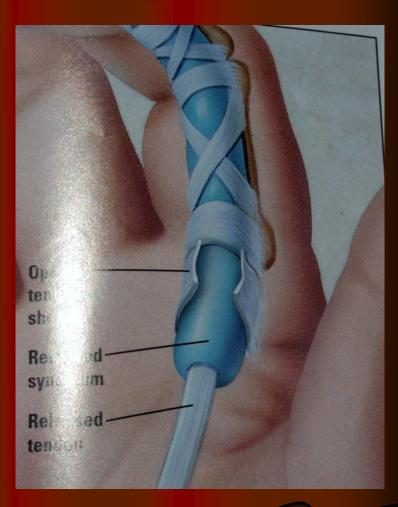

### Trigger digits

- Painful locking and popping when trying to flex and extend a finger or thumb
- Eventually fingers are stuck in one position
- More common in diabetics but cause really unknown
- Steroid injections 1 or 2
- Surgical release

# Ganglion Cysts

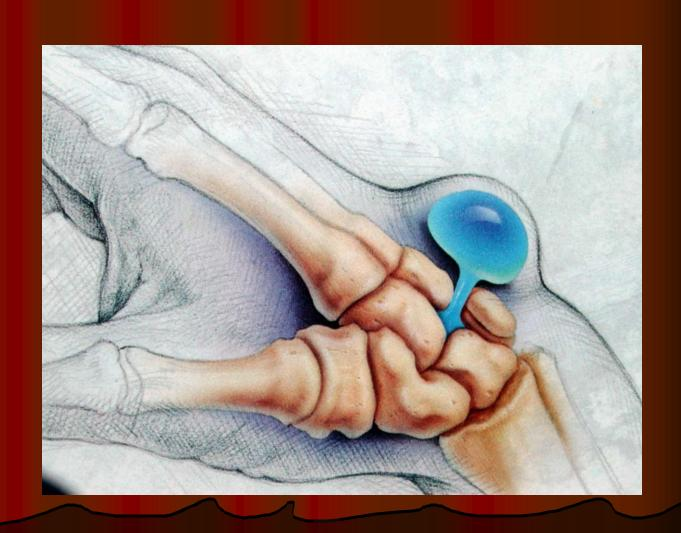

## Ganglion cysts

- Harmless mucous filled sacs that grow out of the wrist or finger joints or tendon sheaths
- Can cause wrist pain and weakness
- Aspiration common with high recurrence
- Surgery successful in about 90%

#### Nolan 1992 Med-art world congress

"the recurring tragedy among musicians are the inordinately longs periods of disability so often associated with easily correctable conditions..."

#### Technical notes

- The use of curved hand keyboard position reduces flexor tendon tensions and resultant force in finger joints
- Average force of keystrokes inversely proportional to playing experience
- Greater keyboard proficiency leads to effortless keyboard strike if the fundamentals are sound from an ergonomic viewpoint



## Knishkowy and Lederman 1986

- Thoracic outlet syndrome-1rst rib resected (2/9) improved
- Carpel tunnel syndrome (2/4) released, improved
- Ulnar neuropathy (1/3) released, improved
- Medial epichondylitis 1 improved but changed careers.

#### 9 Professional musicians

- 7 chronic conditions
  5 returned to highest level of playing
  2 did not
- 2 acute conditions
  both returned to highest level

#### Dawson 1990 MPPA

- 486 musicians
- 6-87 years old
- 52% male
- 48% female

#### **End Results**

- 66 Patients
- As symptomatic88%
- Persistent difficulty 12%
- Complete return to play 79%
- Modified return/ no return 21%

## Poor prognosis/ long rehab time

- Late presentation
- Laceration
- joint contractures
- Nerve/ tendon injuries

#### Why is surgery usually a last resort?

- Many physicians and surgeons fail to see the benefits.
- Musicians think that they will be harmed by the surgery
- Musicians feel that surgeons are unfamiliar with their needs
- Fear of "losing control"

# In general, surgery patients recover faster than non-surgical

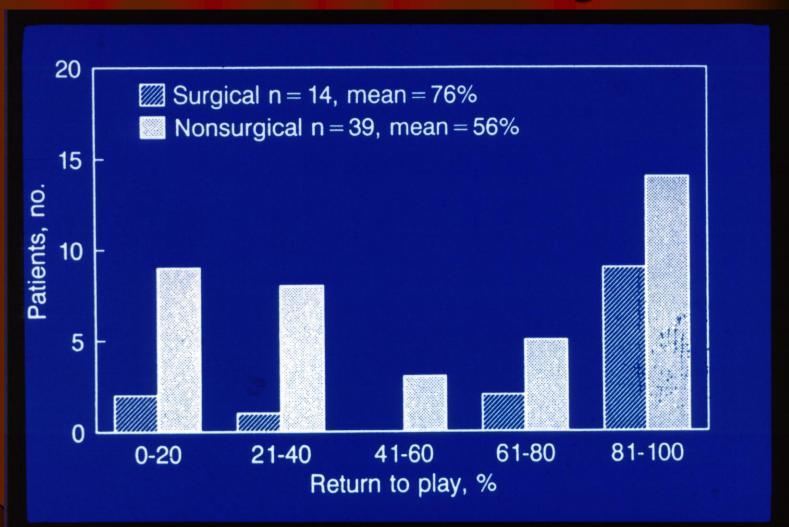

### Long term maintenance

- General conditioning
- Yoga
- Stress, Time management
- Repertoire, style change
- Ultimately, instrument or professional change

## Thank You!



